

Available online at www.sciencedirect.com
ScienceDirect

journal homepage: www.e-asianjournalsurgery.com

CASE REPORT

CrossMark

🙆 🚳 🕗 🧿 🍘

Asian

Journal of Surgery

An unusual cause of acute abdomen— Gas-forming liver abscess due to Salmonella enteritidis

Harry Hok Tee Yu, Simon Tsang, Tan To Cheung*

Department of Surgery, University of Hong Kong, Hong Kong, China

Received 23 January 2013; received in revised form 25 March 2013; accepted 9 July 2013 Available online 23 August 2013

KEYWORDS

acute abdomen; free gas; gas forming; liver abscess; Salmonella enteritidis **Summary** Gas-forming pyogenic liver abscess (GFPLA) is considered to be a very severe form of PLA and carries a high mortality. *Klebsiella pneumoniae* is the most common pathogen responsible for the disease, whereas cases where Salmonella is cited as the cause are very uncommon. We report the first case of a 53-year-old lady suffering from GFPLA due to *Salmonella*, who was successfully treated with surgical drainage. To the best of our knowledge, this is the first case of GFPLA caused by *Salmonella enteritidis* to be reported in the English literature. Copyright © 2013, Asian Surgical Association. Published by Elsevier Taiwan LLC. This is an open access article under the CC BY-NC-ND license (http://creativecommons.org/licenses/by-nc-nd/4.0/).

1. Introduction

Pyogenic liver abscess (PLA) is the most common form of liver abscess. Its incidence varies from 1.1 per 100,000 individuals in Europe to 17.6 per 100,000 in Asia. A rising prevalence rate in liver abscess is also reported.¹ The incidence of gas-forming PLAs (GFPLAs) accounts for 10-20% of all PLAs.

Common presentations of PLA include abdominal pain, fever, chills, nausea and vomiting, and a general feeling of

* Corresponding author. Department of Surgery, University of Hong Kong, Queen Mary Hospital, 102 Pokfulam Road, Hong Kong, China.

E-mail address: tantocheung@hotmail.com (T.T. Cheung).

illness. However, the classical triad of abdominal pain, fever, and chills may only account for a third of patients.¹ Overall, 32.5% of GFPLA patients may present with shock, compared to 11.7% in the nongas-forming group.²

Because the mortality of patients suffering from GFPLA can be as high as 27.7% as compared with the 14.4% mortality in the nongas-forming group,² prompt recognition of the condition upon presentation is crucial. Any delay in treatment may result in hospital mortality.

2. Case report

A 53-year-old woman, who works as a waitress in a restaurant, was admitted through the emergency

http://dx.doi.org/10.1016/j.asjsur.2013.07.014

1015-9584/Copyright © 2013, Asian Surgical Association. Published by Elsevier Taiwan LLC. This is an open access article under the CC BY-NC-ND license (http://creativecommons.org/licenses/by-nc-nd/4.0/).

department for fever and epigastric pain radiating to the back. Apart from osteoarthritis of the knees, which was relieved by simple analgesia, she has enjoyed good health in the past.

An examination on admission revealed epigastric tenderness, dyspnea, and decreased breath sound on the right. Her white blood cell count was 23×10^9 /L on admission, and the serum bilirubin level was 45 µmol/L. Other laboratory results were as follows: serum alkaline phosphatase level, 132 U/L; serum aspartate aminotransferase level, 328 U/L; serum alanine aminotransferase, 376 U/L; international normalized ratio, 1.8; serum glucose level, 1.7 mmol/L.

Radiography of the chest was performed (Fig. 1). The chest X-ray showed mild haziness over the right lower zone of the lung. In addition, there was a lucency occupying the right subphrenic area. In view of the patient's clinical condition and abnormal chest X-ray result, an urgent computed tomography (CT) scan of the abdomen with contrast was performed that showed a 16.5-cm gas-forming liver abscess involving segments 6-8 (Fig. 2).

CT-guided drainage of the liver abscess was performed, but only a minimal amount of pus was obtained. The patient continued to run a high fever with hypotension. A decision was made to perform laparotomy and open drainage of the liver abscess. During the laparotomy, a large amount of turbid fluid was noted in the peritoneal cavity. The liver was grossly edematous and the large abscess was seen at the dome of the liver with pus and gas discharge. Open drainage was then performed. Operative cholangiogram showed contrast leakage into the abscess cavity, indicating the communication of the bile duct to the abscess. The common bile duct was explored, and a T-tube was placed to facilitate biliary drainage in a controlled manner (Fig. 3). Abdominal drains were placed in the abscess cavity and the subhepatic area. The patient was supported in the intensive care unit after the operation. Both abscess tissue and pus only yielded Salmonella

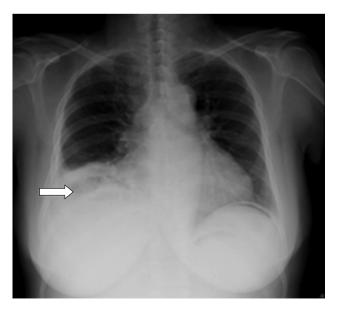

Figure 1 Erect chest X-ray on admission: lucency below the right diaphragm.

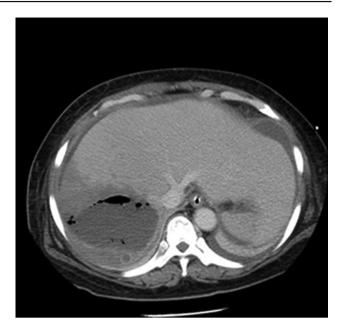

Figure 2 Contrast computed tomography: faintly rimenhancing gas-forming abscess in the right lobe of the liver.

enteritidis. The bacteria were sensitive to piperacillin. A histology section of the abscess did not yield any evidence of malignancy. The abdominal drains were removed 3 weeks after the operation. The patient was given 3 weeks of intravenous piperacillin and 3 weeks of oral amoxicillin/ cavulanate, and was discharged home 49 days after the procedure. The T tube was removed 6 weeks after the operation. A reassessment contrast CT scan showed resolution of the liver abscess at 3 months after the operation (Fig. 4).

3. Discussion

GFPLA is a rare condition that carries a high mortality. The usual cause of PLA is mainly due to portal seeding from appendicitis and diverticulitis. With the improvement of antibiotics, biliary tract diseases have become the most common identifiable cause, although most of them are cryptogenic in origin.³ Patients with compromised immunology may be more often affected. Diabetes mellitus is not regarded as a cause of PLA; however, a high prevalence of the disease is noted among patients suffering from PLA in Asia. Reports suggested that about 43% of patients suffering from PLA are known to have diabetes.^{1,4} An even higher proportion of diabetic patients are noted in gas-forming entities associated with higher mortality rates.^{1,2,4}

In the management of this patient, a prompt decision to operate was made. Apart from drainage of the liver abscess, cholecystectomy was performed as cholecystitis was the usual source for liver abscess formation. Operative cholangiogram was performed in the same operation to identify the presence of a possible biliary stone or sludge that could have led to liver abscess formation. Because the liver abscess contained a large portion of solid debris, open drainage and debridement of the abscess had been performed. The displaced intrahepatic duct was unavoidably broken down together with the abscess. Because the

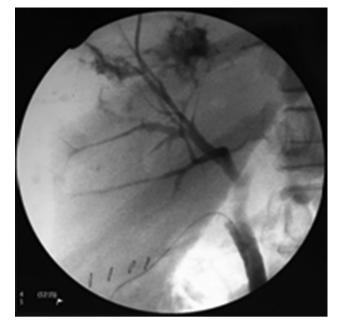

Figure 3 Operative cholangiogram: contrast extravasation via right anterior bile duct into the abscess.

operative cholangiogram had successfully identified the leakage, exploration of the common bile duct and T-tube placement for external drainage was performed. The Ttube placement aimed to ensure adequate drainage of the bile and enhanced the healing of the biliary system. Alternatively, Endoscopic retrograde cholangiopancreatography (ERCP) could be performed after the operation if persistent leakage of the bile is noted in the drainage tube. Because the patient was in shock during the operation, the surgeon decided to advocate a more definitive approach for biliary drainage. In our institute, T tubes are usually removed 6 weeks after the operation in order to allow a

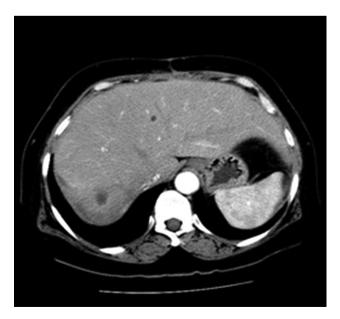

Figure 4 Computed tomography scan after 3 months showed regression of the liver abscess without gas content.

complete maturation of the T-tube track. (We had an unpleasant experience of leakage from the tract when the T tube was removed prematurely.)

The usual organisms found in the liver abscess were Gram-negative bacterium. Mezhir et al³ reported that multiple microorganisms were usually cultured in Western countries, and the most common species include Streptococcus, Enterococcus, and Escherichia coli. By contrast, studies in Asia showed that Klebsiella pneumoniae were the most predominant bacteria (63-79%), followed by Escherichia coli. Single microorganisms were responsible in the majority of cases in Asia.^{1,2,5,6} In the case of GFPLAs, K. pneumoniae is the most frequently cultured organism, accounting for 87% of cases.² Salmonella is a rare pathogen for PLAs. Since 2000, only two reports of Salmonellarelated PLA have appeared in the English literature. Both reports found that patients with immunocompromised status were at risk for this condition.^{7,8} This study represents the first report of a GFPLA due to Salmonella species without an underlying pathology.

GFPLA is a condition where vigorous metabolism and growth of bacteria are seen. Bacteria obtain their energy through fermentation of glucose, which leads to an accumulation of acids and introduction of an acidic environment. Salmonella, a gas-forming microorganism, will produce formic hydrogen lyase, which converts formic acid to CO_2 and H_2 . The accumulation of gas involves the increased production of gas, impaired transportation of gas, and equilibrium between the gas in the local tissue and that in the abscess.⁹ Salmonella-related GFPLA is rare. Our case is the first report since Lee et al⁷ had reported a spontaneous GFPLA by the bacteria within a hepatocellular carcinoma. The gas-forming ability of Salmonella is also reported in other organs.¹⁰

Empirical antibiotics are mandatory for the treatment of PLA. Systemic antibiotics alone have been shown to be effective for small-sized abscesses (<3 cm) in well-selected patients.¹¹ Drainage of the abscess, either percutaneous or operative, facilitates recovery in larger size abscesses. There is no consensus on the mode of drainage with regard to the characteristics of the abscess. Hope et al¹¹ reported that 83% of uniloculated abscesses larger than 3 cm can be drained percutaneously, whereas only 33% of the complex multilocular abscess can be drained percutaneously. Tan et al⁶ also suggested that surgical drainage for abscesses larger than 5 cm provides better clinical outcome in terms of reduced need for reintervention and shorter hospital stays, with comparable morbidity and mortality rates. However, others reported conflicting results.³ In general, percutaneous drainage is regarded as the priority choice in view of the improvements in imaging and avoidance of general anesthesia. Surgical drainage is reserved for those who had been unresponsive to medical treatment and for whom the percutaneous option failed, and those who had ruptured abscess with peritonitis, anatomical difficulty in performing percutaneous drainage, or primary intra-abdominal pathology.^{1,2,5} Nonetheless, if biliary communication is evident, concomitant biliary drainage should be considered.

The prognosis of the PLA can be predicted by the severity of the disease at presentation. A retrospective study had reviewed 298 patients suffering from PLA. A multivariate analysis identified GFPLA, anaerobic infection,

Acute Physiology and Chronic Health Evaluation II (APACHE) II score, and Simplified Acute Physiology II (SAP II) score as independent variables and to be statistically significantly affecting the mortality rate of PLA. In patients affected by PLA, an APACHE II score of more than 14 or a SAP II score of more than 27 resulted in a markedly increased risk of mortality, whereas an APACHE II score lower than 6 or a SAP II score below 22 indicated a zero mortality rate.⁵ Our patient is classified as a high-risk patient because she has an APACHE II score of 6 and a SAP II score of 31.

Immediate diagnosis of the condition, decisive surgical management, and dedicated intensive care during the postoperative period are the key to surviving this critical disease.

References

- Tian LT, Yao K, Zhang XY, et al. Liver abscesses in adult patients with and without diabetes mellitus: an analysis of clinical characteristics, features of the causative pathogens, outcomes and predictors of fatality: a report based on a large population, retrospective study in China. *Clin Microbiol Infect*. 2012;18:E314–E330.
- 2. Chou FF, Sheen-Chen SM, Chen YS, Lee TY. The comparison of clinical course and results of treatment between gas-forming and non-gas-forming pyogenic liver abscess. *Arch Surg.* 1995; 130:401–405.

- Mezhir JJ, Fong Y, Jacks LM, et al. Current management of pyogenic liver abscess: surgery is now second-line treatment. J Am Coll Surg. 2010;210:975–983.
- 4. Yang CC, Chen CY, Lin XZ, et al. Pyogenic liver abscess in Taiwan: emphasis on gas-forming liver abscess in diabetes. *Am J Gastroenterol*. 1993;88:1911–1915.
- Chen SC, Huang CC, Tsai SJ, et al. Severity of disease as main predictor for mortality in patients with pyogenic liver abscess. *Am J Surg.* 2009;198:164–172.
- 6. Tan YM, Chung AYF, Chow PKH, et al. An appraisal of surgical and percutaneous drainage for pyogenic liver abscesses larger than 5 cm. *Ann Surg.* 2005;241:485–490.
- 7. Lee CC, Poon SK, Chen GH. Spontaneous gas-forming liver abscess caused by Salmonella within hepatocellular carcinoma: a case report and review of the literature. *Dig Dis Sci.* 2002;47: 586–589.
- Chou YP, Changchien CS, Chiu KW, et al. Salmonellosis with liver abscess mimicking hepatocellular carcinoma in a diabetic and cirrhosis patient: a case report and review of the literature. *Liver Int*. 2006;26:498–501.
- Lee HL, Lee HC, Guo HR, et al. Clinical significance and mechanism of gas formation of pyogenic liver abscess due to *Klebsiella pneumoniae*. J Clin Microbiol. 2004;42: 2783–2785.
- 10. Hung PH, Chiu YL, Hsueh PR. Gas-forming splenic abscess due to *Salmonella enterica* serotype enteritidis in a chronically hemodialyzed patient. *J Microbiol Immunol Infect*. 2007;40: 276–278.
- 11. Hope WW, Vrochides DV, Newcombe WL, et al. Optimal treatment of hepatic abscess. *Am Surg.* 2008;74:178–182.